

Space Physiology

Human Health and Performance Academy Lecture

Visual Impairment and Intracranial Pressure (VIIP):

**What is it and what does it tell us about
Spaceflight Physiology?**

**Jennifer Fogarty, PhD
Clinical Translational Scientist
Space and Clinical Operations Division
Human Health and Performance Directorate
January 17, 2013**



Contributors

- Christian Otto
 - Dave Francisco
 - JD Polk
 - Ashot Sargsyan
 - Doug Hamilton
- LSAH - epidemiology
 - BDRA – increment roll up
 - HRP HHC Element
 - VIIP RCAP
 - VIIP IWG

Agenda

- Duration of Spaceflight
 - Historical Context
 - Spaceflight Physiology
 - Data Collected
 - Countermeasures
 - Transition to Operations
- Visual Impairment and Intracranial Pressure
 - Incidence
 - Vascular, Central Nervous, Ocular components
 - Cardiovascular Physiology Refresher
 - Fluid shift
 - Imaging of the Eye and Evidence
 - Theory - ICP
 - Clinical Practice Guideline



Human Spaceflight Experience: The Long and the Short of it...





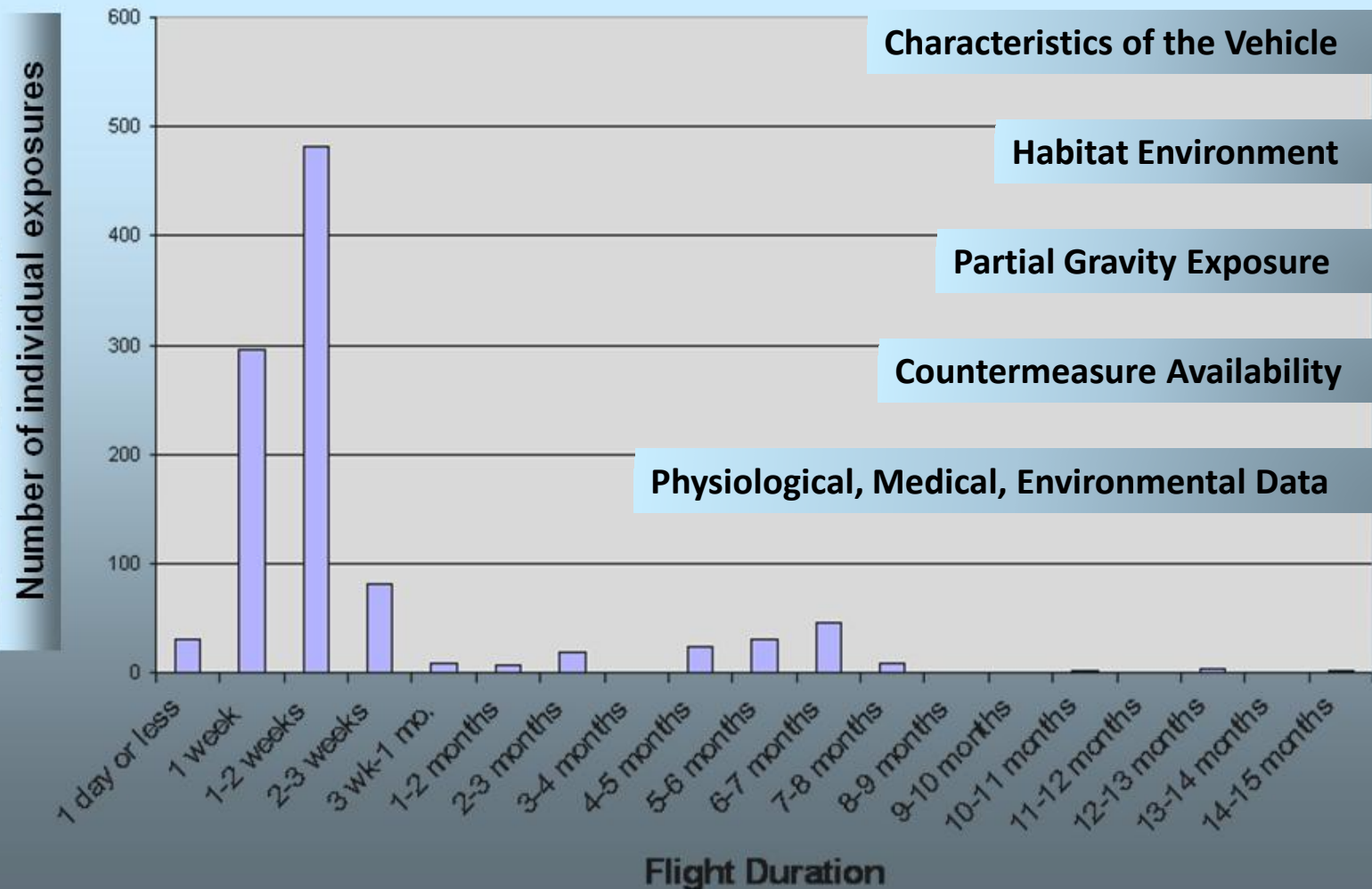

Historical Perspective

- Gemini 5 (8 day mission)
 - Visual Tester in-flight
 - Visual acuity measurement program
 - Large rectangles at ground sites in Texas and Australia.
 - No changes noted in astronaut visual acuity postflight.
 - Duntley et al, 1966
- Apollo
 - Retinal vascular photography reveals retinal vessels “decreased in size” at 3.5 hours into flight.
 - 100% oxygen atmosphere
 - No visual acuity changes
 - Hawkins and Zieglschmid, 1975



Shuttle

- 10-14 day missions
 - Anecdotal reports of vision changes, but return to baseline.
 - 1 astronaut with bilateral lens implants
 - No optic disc edema cases, but an occasional choroidal fold.
- 122 crewmembers between 1995 and 1998, 15% indicated decrements in near vision on orbit. Returns to baseline.
 - Paloski et al 2008



Differences Between Historical and Present

- Missions were 5 to 17 days generally (Skylab a notable exception)
- Astronaut age was mean of 38
- MRI and OCT not available
- Spacecraft ranged from 5.0 psi to 10.7 psi to 14.7 psi with varying oxygen concentrations
- Missions average 6 months on ISS
- Astronaut mean age 46.7
- MRI, OCT, Telemedicine fundoscopy
- 14.7 psi, 21% oxygen
- Robust exercise suite



Human Response to Spaceflight

Astronauts experience a spectrum of adaptations in flight and post flight

Exposures:

Launch & Landing
Loads

Microgravity

Closed Environment
(air and water)

Confined Habitat

Radiation Exposure



Balance disorders
Cardiovascular deconditioning
Decreased immune function
Muscle atrophy
Bone loss

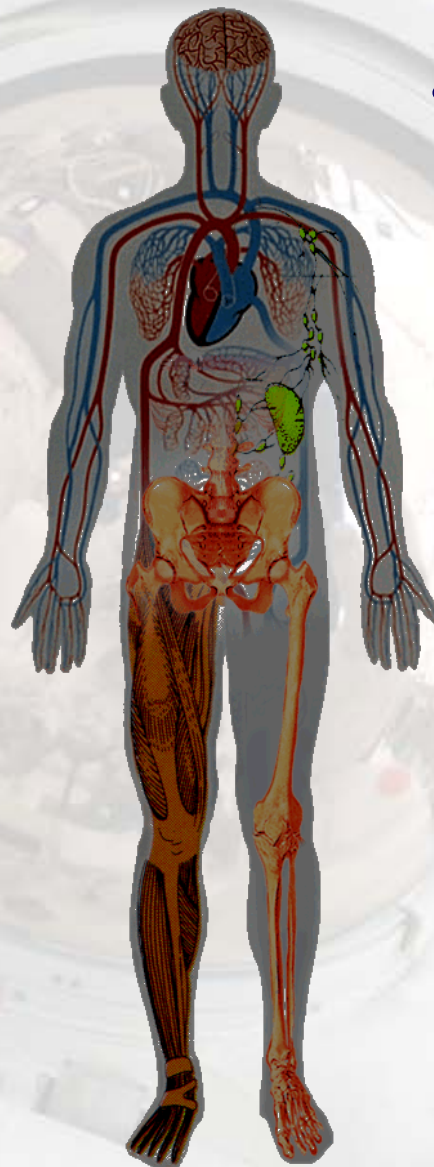

- Neurovestibular
- Cardiovascular
- Skeletal
- Muscular
- Immunological
- Nutritional
- Behavioral



Time Course of Physiological Changes During Weightlessness





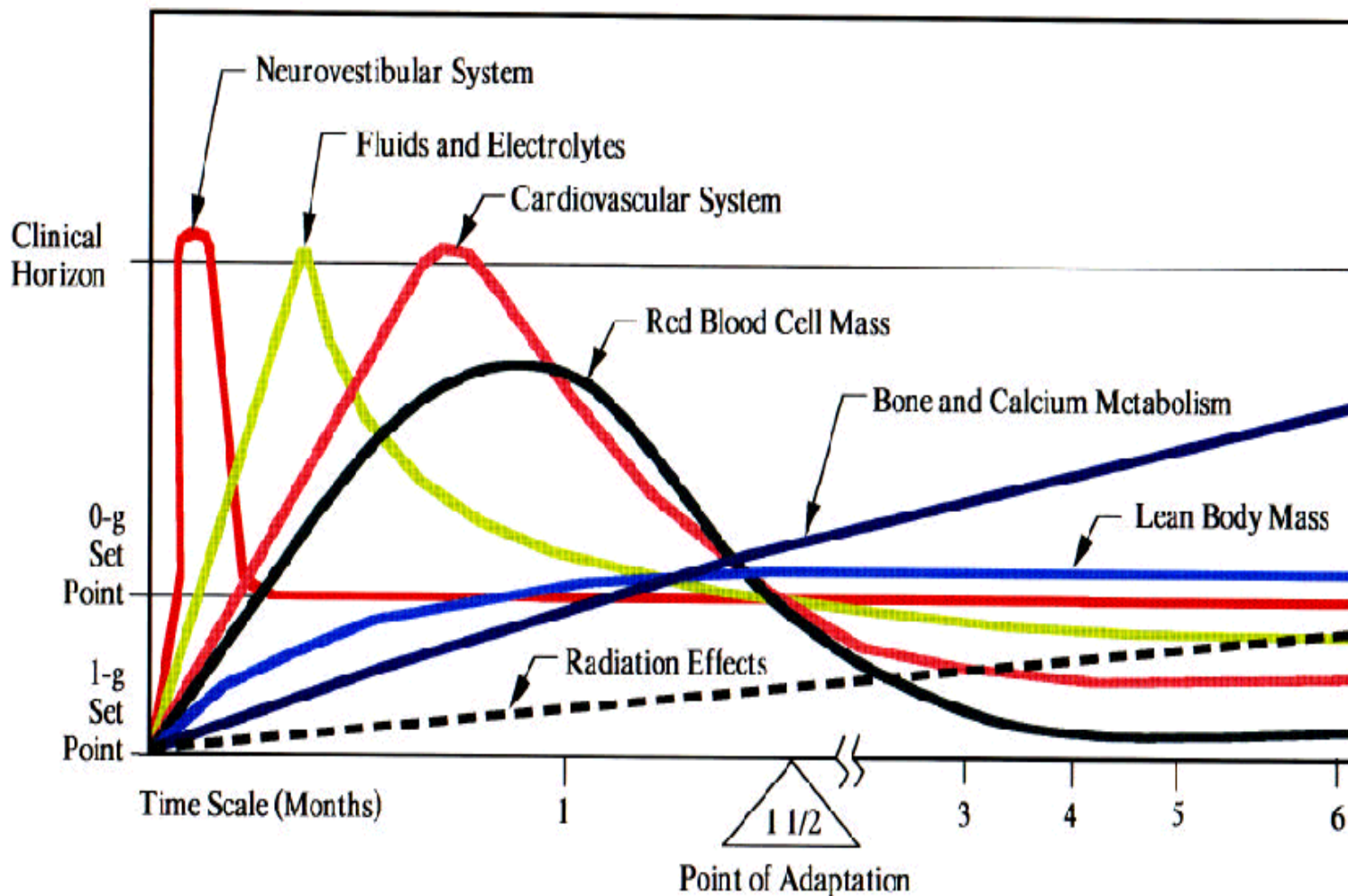

Physiological & Psychosocial Manifestations Associated with Space Flight

Bone

- ↓ Bone mineral content
- ↓ Bone mineral density
- ↑ Urinary calcium
- ↑ Renal stone risk

Skeletal Muscle

- ↓ Skeletal muscle mass
- ↓ Skeletal muscle strength
- ↓ Skeletal muscle endurance
- ↓ Skeletal muscle capillary density

Neurosensory

- ↑ Vestibular disturbances
- ↑ Space motion sickness
- ↓ Sensorimotor function
- ↓ Postural & locomotor stability

GI/Pharmacokinetics

- ↓ GI motility and PK



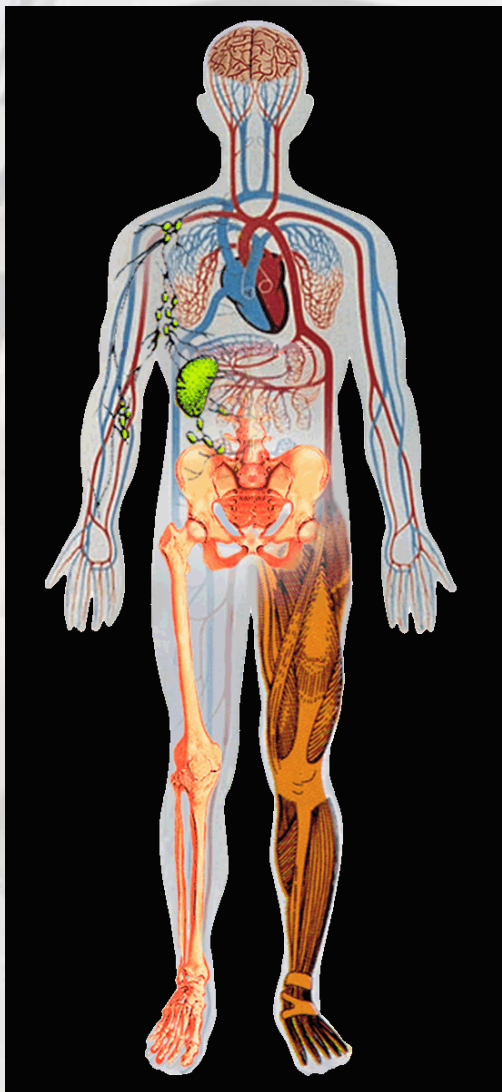

Cardiovascular

- ↓ Fluid volume
- ↓ Orthostatic tolerance
- ↓ Aerobic capacity
- ↑ Arrhythmias

Psychosocial

- ↑ Team issues
- ↑ Confinement issues
- ↑ Fatigue
- ↑ Stress
- ↑ Errors
- ↓ Cognitive Function

Environmental

- ↑ CO₂ (2-5 mmHg)*
- ↑ Hearing loss due to acoustics
- ↑ Radiation exposure
- ↑ Risk of cataracts/cancers
- ↑ Skin irritations due to microbial growths



Biomedical Data

- Data Collected via Medical Requirements
- Assessments of:
 - Bone
 - Cardiovascular
 - Aerobic Fitness
 - Sensory Motor
 - Functional Fitness
 - Nutritional Status



International Space Station

Medical Requirements collect physiological, medical and environmental data



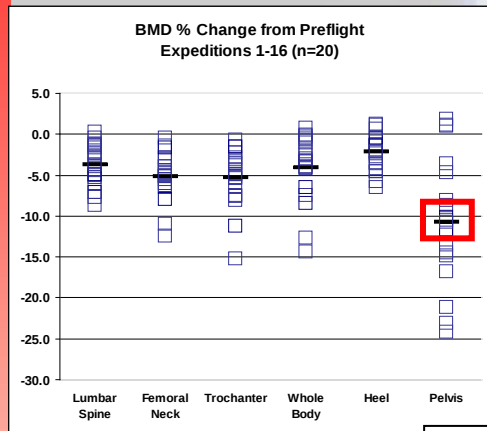

Pelvis
 $\text{Loss}_0 = 7.7\%$ Recovery Half-life = 97 d



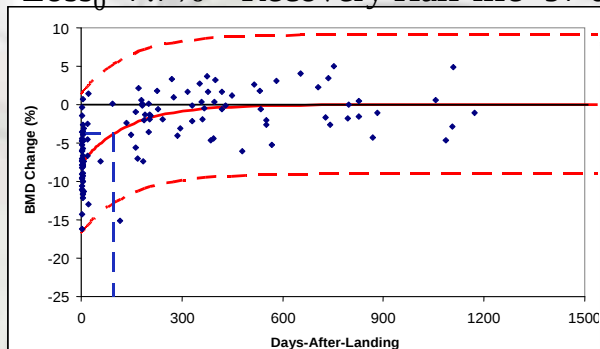

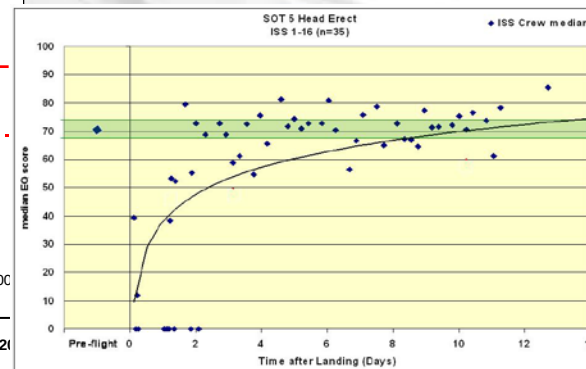

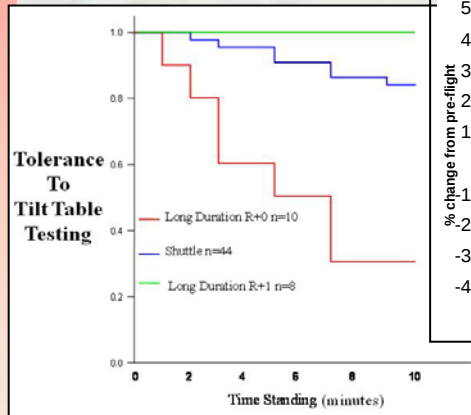

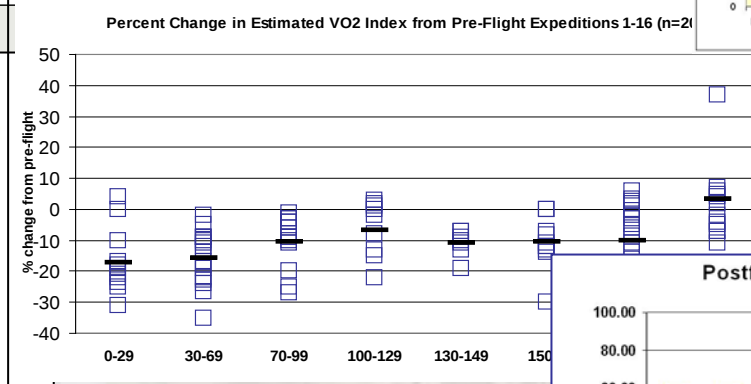

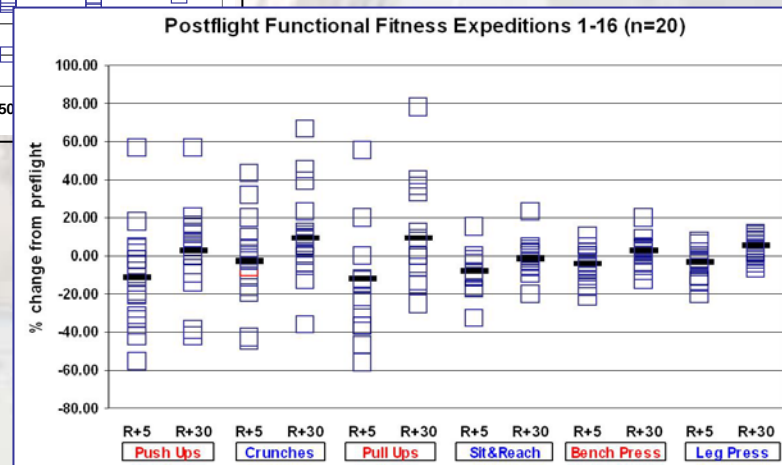

Data can be used to assess the individual or the population



Bone compartments or bone types

Cancellous “Spongy” Bone/Trabecular Bone

PROXIMAL FEMUR

Trochanter

Femoral
Neck

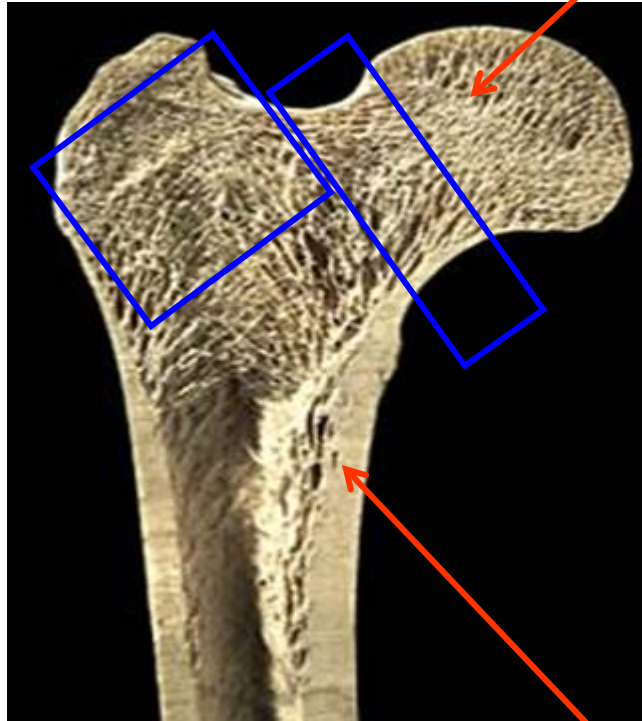

VERTEBRAL BODY

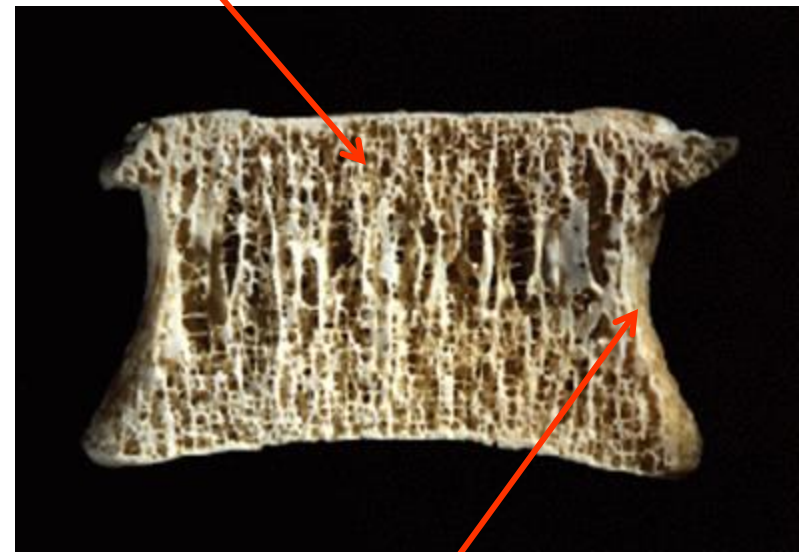

Cortical Bone/ “Compact Bone”

An example of a spaceflight adaptation that is well described but still lacks understanding of time course, recovery, and long term risk



ISS Exercise Hardware Availability Timeline



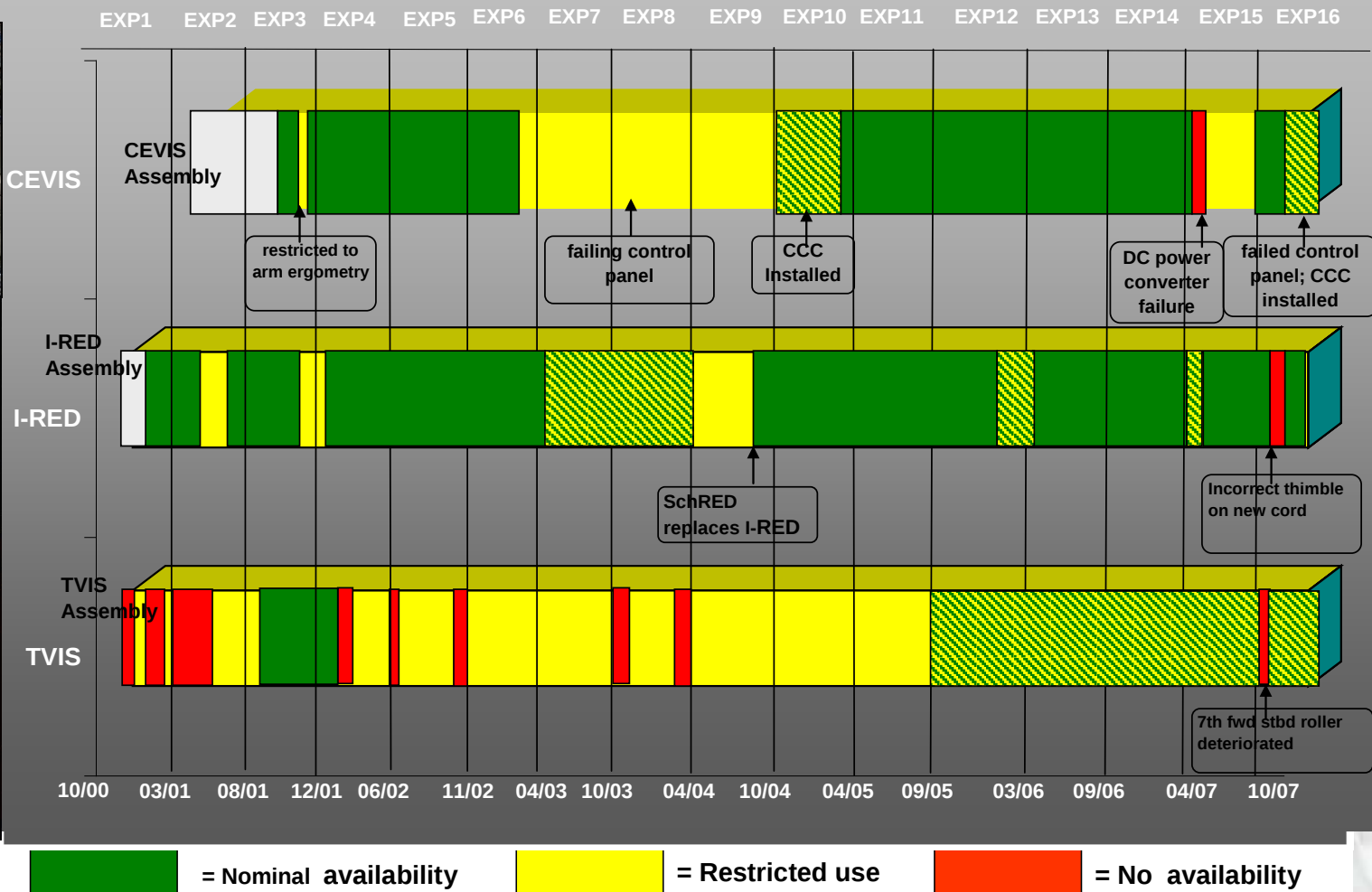



Research

Countermeasures

Operational





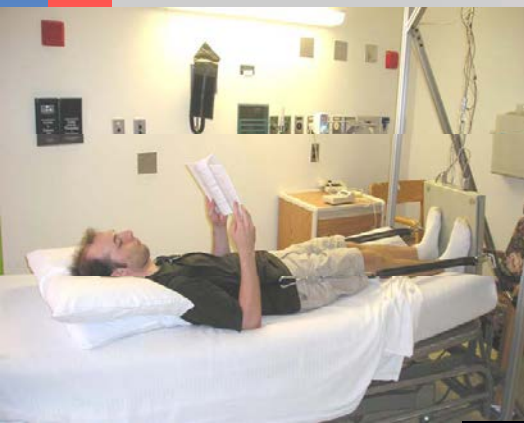

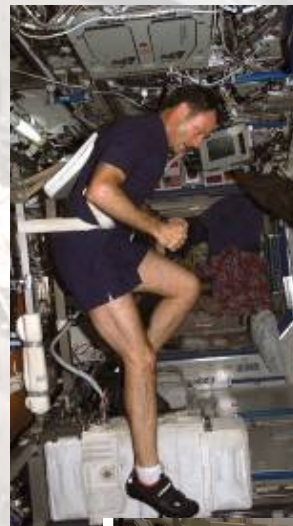

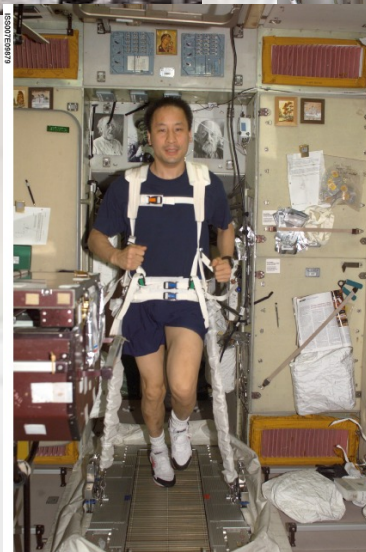

A consequence of human spaceflight

- **Visual Impairment and Intracranial Pressure (VIIP)**
- **What is the problem?**
 - Optic Disc Edema, Globe Flattening, Choroidal Folds, Hyperopic Shifts and Raised Intracranial Pressure has occurred in Astronauts During and After Long Duration Space Flight
- **What is the risk?**
 - Given that all astronauts experience a microgravity-induced cephalad fluid shift and that both symptomatic and asymptomatic individuals have exhibited optic nerve sheath edema on MRI, there is a high probability that all astronauts have some degree of idiopathic intracranial hypertension. Those that are susceptible (due to eye architecture, anatomy, narrow disc, etc.) have a high likelihood of developing either choroidal folds or papilledema, and the degree of edema will determine impairment and long-term or permanent vision loss.



A consequence of human spaceflight

- Visual Impairment and Intracranial Pressure (VIIP)
 - Operational processes (medical requirement) put in place to diagnose and manage 2008 (fundoscope and eye ultrasound)
 - Sentinel case found retrospectively (2005; Exp 11)
 - Integrated approach kicked off to address the issue: 2010
 - Research and Clinical Advisory Panel formulated in 2011
 - Occupational Health Research Protocol developed 2012
 - 9 Studies funded in 2012



Vision Impairment & Intracranial Pressure Risk Update

Incidence Rate



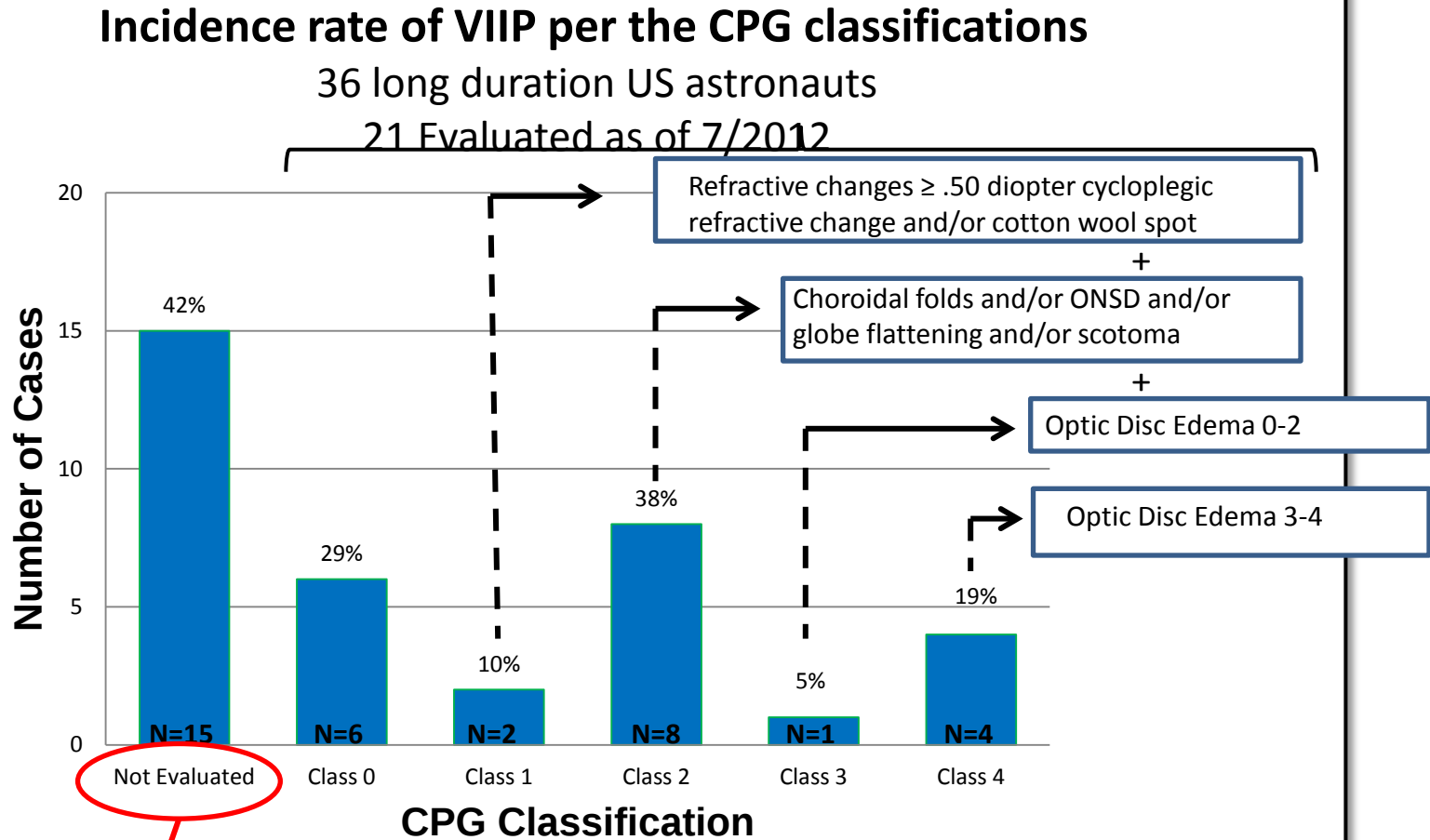

These crewmembers did not have MRIs, OCTs or cycloplegic refraction – NASA is in the process of obtaining this information/evaluation

21 crew members have been evaluated
15 have symptoms – $15/21 = 71\%$
Class 3 and 4 – $5/21 = 24\%$



VIIP: A Three-Part Story

1. The Vascular System



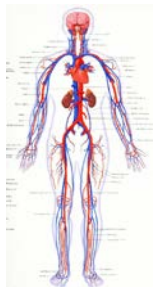

Demographic

Gender
Age
Race

Body Composition

Height
Weight
% Lean Body Mass
%Fat Body Mass

Cardiac

Resting Blood pressure
Resting Cardiac output

Biochemistry

Homocysteine
Lipids (LDL, HDL, TGs)
Serum Insulin
HbA1c
Fasting serum glucose

Fitness

MVO2 (max oxygen uptake)

+

2. The Brain



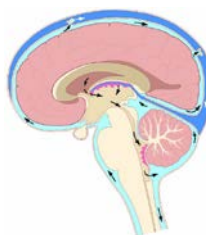

MRI Intracranial (Pre/Post)

Peak CSF flow
CSF Production
Globe Flattening
Globe Axial Length
Optic Nerve Tortuosity

Ultrasound (Pre/In/Post)

ONSD
Nerve/Sheath Ratio

Environmental

CO2 Levels

+

3. The Eye



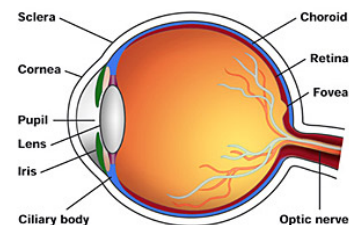

Intraocular pressure

Corneal Thickness

Visual acuity (Pre/In/Post)

Refractive error (Pre/Post)

Optic Disc:Cup ratio (Pre/Post)

OCT (Pre/Post)

RNFL
RPE angle
Optic nerve head
Choroidal Folds

High Res Retinal Photography

Retinal hemorrhages
Cotton wool spots

Optical Biometry (Pre/Post)

Globe axial length



Cardiovascular Physiology Background



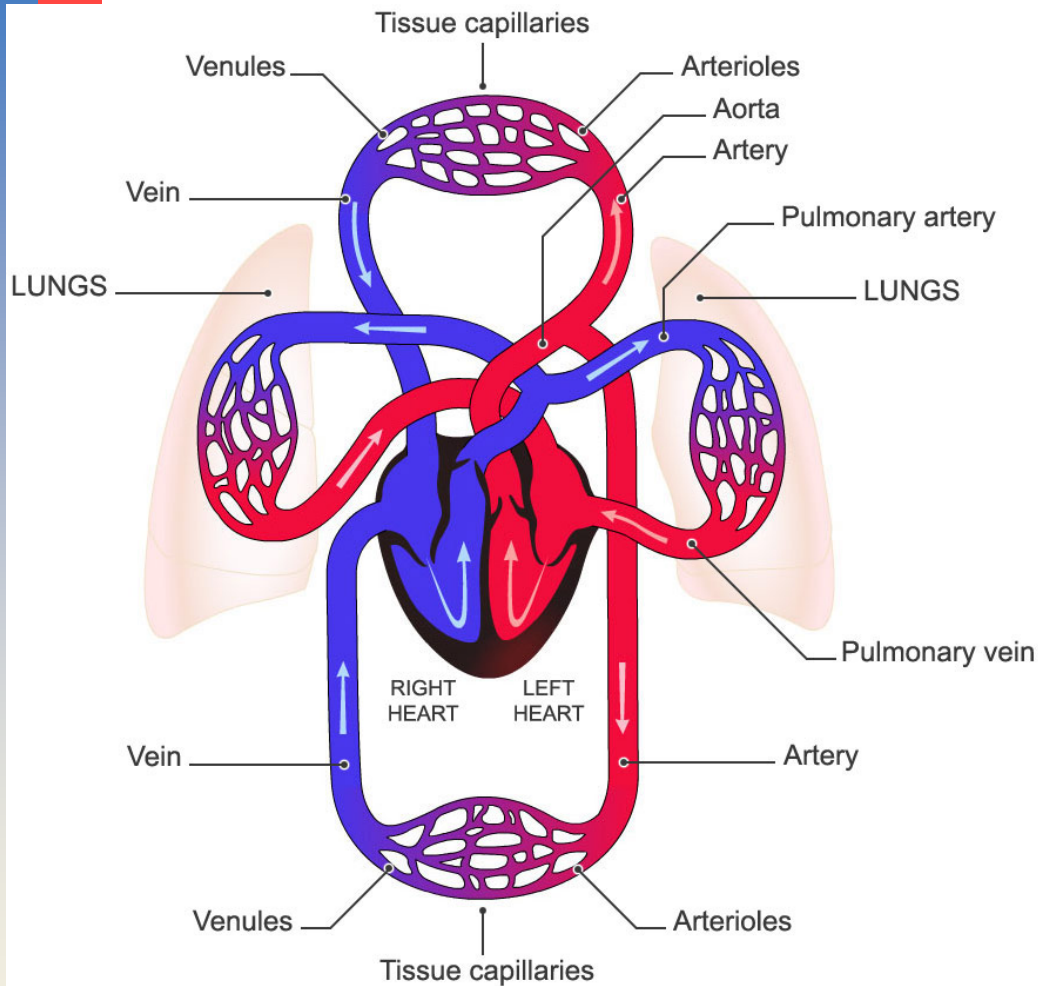

Blood Vessel Compliance $C = \frac{\Delta V}{\Delta P}$

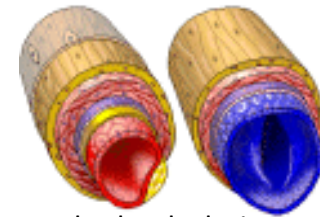

webschoolsolutions.com

Venous compliance is approximately 30 times larger than arterial compliance

Starling Equation:

hydrostatic and oncotic forces (the so-called **Starling forces**) in the movement of fluid across capillary membranes



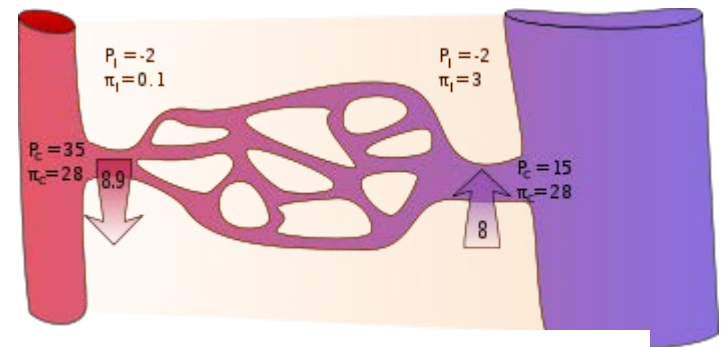

The Starling equation reads as follows:

$$J_v = K_f([P_c - P_i] - \sigma[\pi_c - \pi_i])$$



Fluid Shifts during Space Flight

In space, the fluid tends to redistribute toward the chest and upper body. At this point, the body detects a “flood” in and around the heart.

On Earth, gravity exerts a downward force to keep fluids flowing to the lower body.



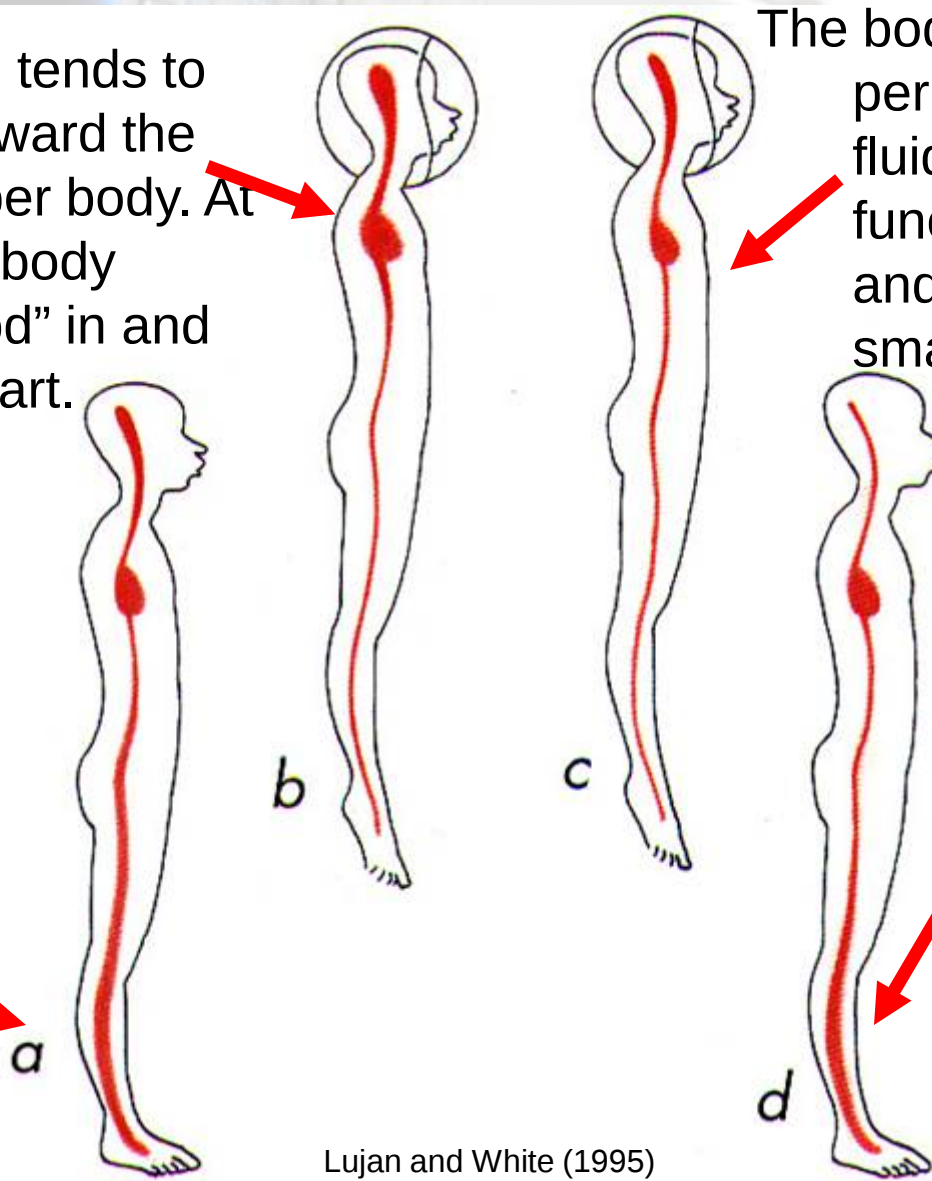

The body rids itself of this perceived “excess” fluid. The body functions with less fluid and the heart becomes smaller.

Upon return to

Earth, gravity again pulls the fluid downward, but there is not enough fluid to function normally on Earth.

Lujan and White (1995)

Redistribution of Venous Pressures From 1G to 0G

Standing 1G



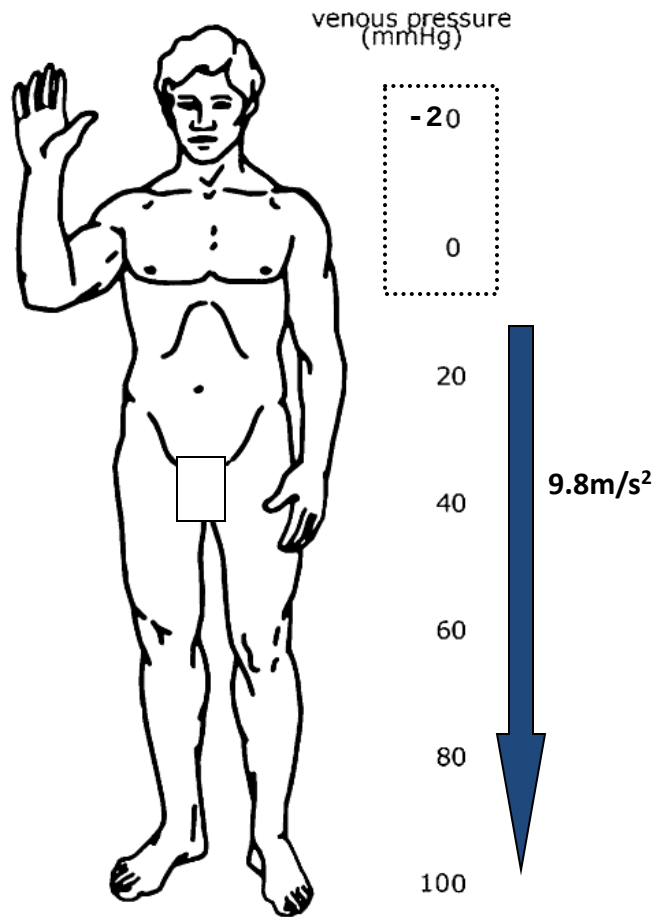

0G



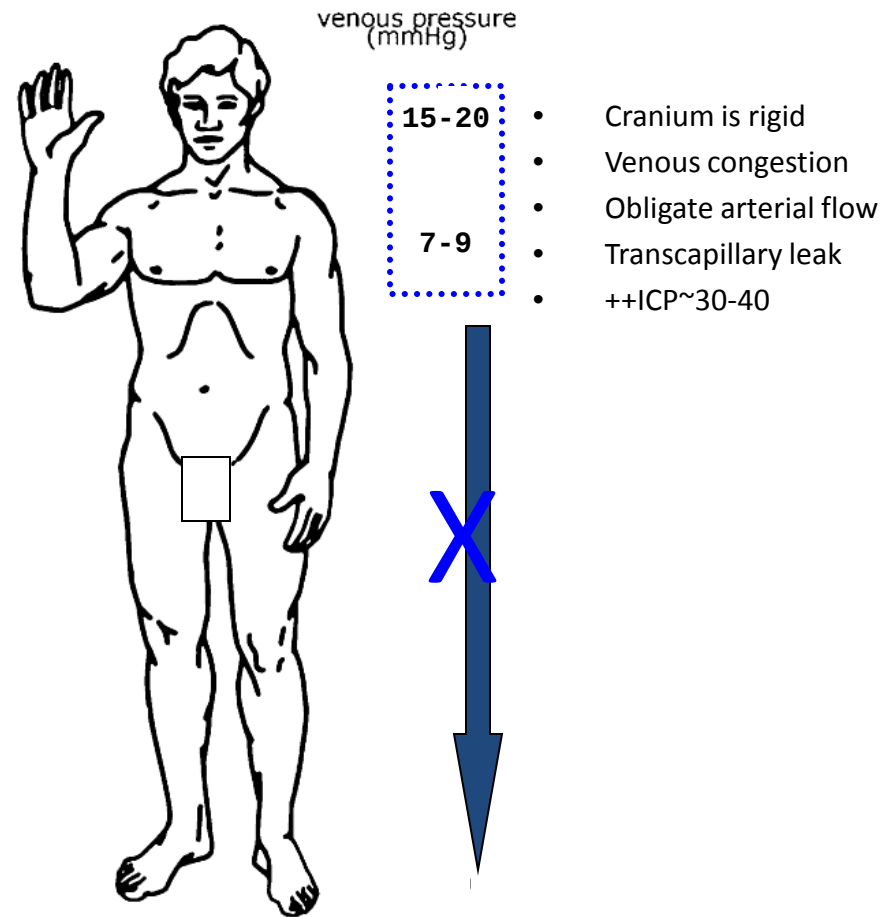

- Cranium is rigid
- Venous congestion
- Obligate arterial flow
- Transcapillary leak
- ++ICP~30-40

1. Hirvonen et al. Hemodynamic changes due to Trendelenburg positioning and pneumoperitoneum during laproscopic hysterectomy, *Acta Anaesthesiologica Scandinavica*. 1995

2. Hinghofer-Szalkay Gravity, the hydrostatic indifference concept and the cardiovascular system. *European Journal of Applied Physiology*, 2010

3. Chapman et al. The Relationship between Ventricular Fluid Pressure and Body Position in Normal Subjects with Shunts. *Neurosurgery* 1990

4. Gisolf et al. Human cerebral outflow pathway depends on posture and central venous pressure. *Journal of Physiology*, 2004.



Integrated Vision Impairment & Intracranial Pressure Project

Risk Background - Symptoms

Background:

- 15 known “clinical cases” (of 36 long duration crew members)
 - Each with different degrees of symptoms
 - Does not currently include data from international partners
 - Current assessment of Russian participation underway

•Hyperopic Shifts

-Up to +1.75 diopters



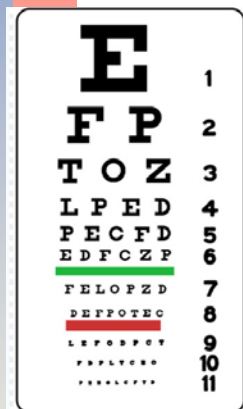

•Globe Flattening

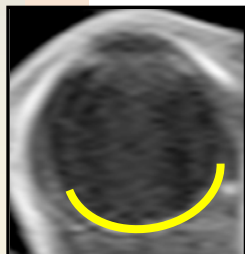

Normal Globe



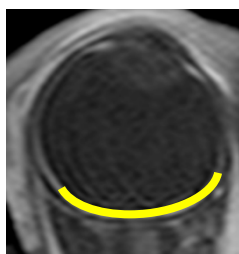

Flattened Globe

MRI Orbital Image showing globe flattening

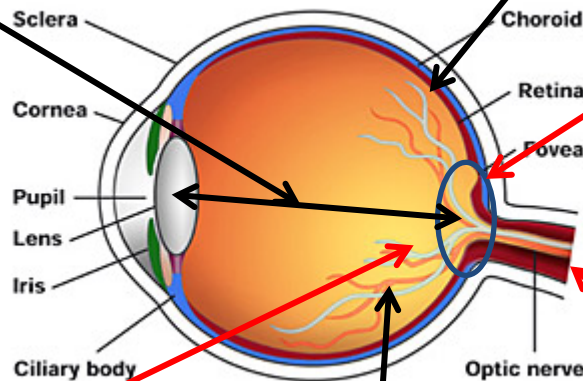

•Choroidal Folds

parallel grooves in the posterior pole



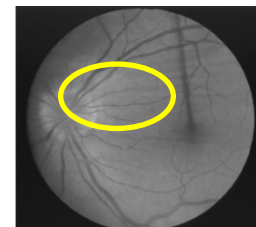

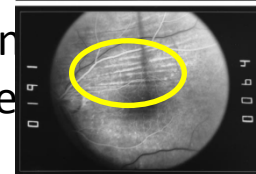

•Optic Disc Edema (swelling)



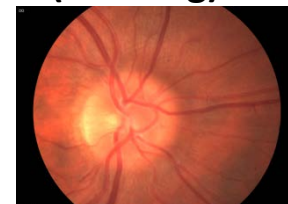

•Scotoma

Altered/Disrupted Visual Field

•Altered Blood flow “cotton wool” spots



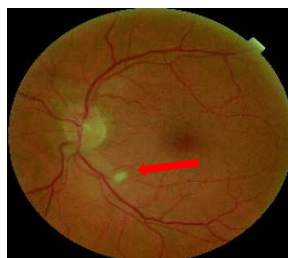

For NASA Internal Use Only

•Increased Optic Nerve Sheath Diameter



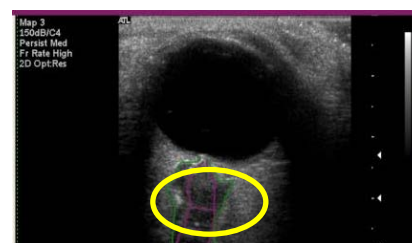

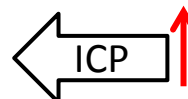

Current Hypothesis

1. Fluid Shift due to Microgravity



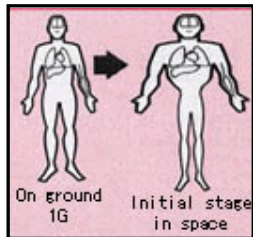

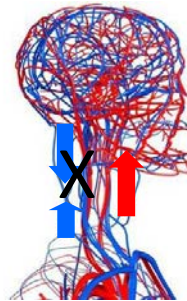

2. Fluid shift causes increased intracranial pressure (ICP) (?)



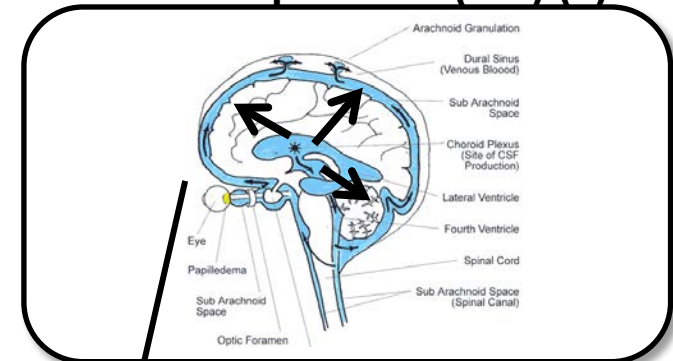

3. ICP transmitted to optic nerve and eye



•Hyperopic Shifts

-Up to +1.75 diopters

•Optic Disc Edema (swelling)

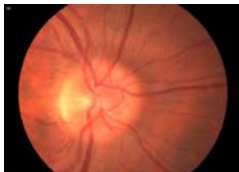

•Choroidal Folds

parallel grooves in the posterior pole



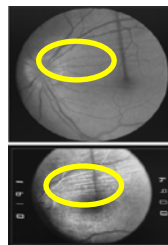

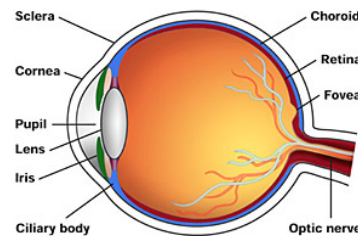

•Globe Flattening



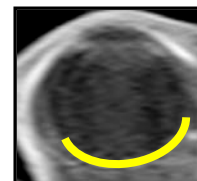

Normal Globe



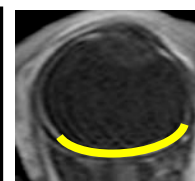

Flatten Globe

•Increased Optic Nerve Sheath Diameter





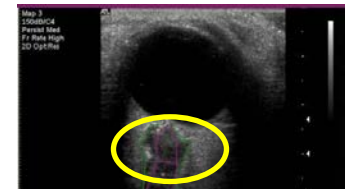

Scotoma

Changes in visual acuity are assessed with regular vision testing on orbit

VIIP- Hardware On –Orbit Ocular Measures

- Ultrasound is used to track optic nerve sheath diameter and globe flattening pre-, in-, and post flight
- Current fundoscope (PanOptic) can not detect choroidal folds
- New Hardware:
 - Fundoscope with better resolution (ISS CR Approved June 2012)
 - Will give qualitative data
 - Optical Coherence Tomography (OCT)
 - Will give quantitative data: progression of choroidal folds and nerve fiber layer changes

Increased Optic Nerve Sheath Diameter



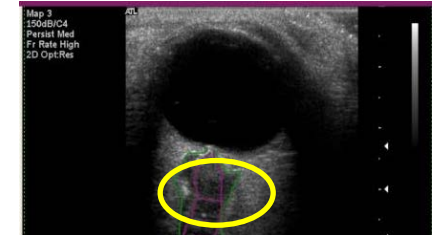

Choroidal Folds - parallel grooves in the back of the eye



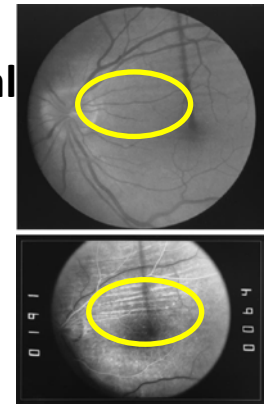

Optic Disc Edema



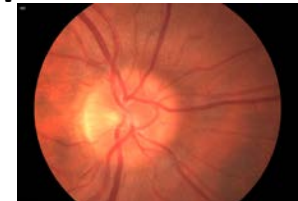

Altered Blood flow “cotton wool” spots



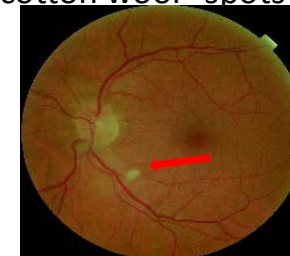

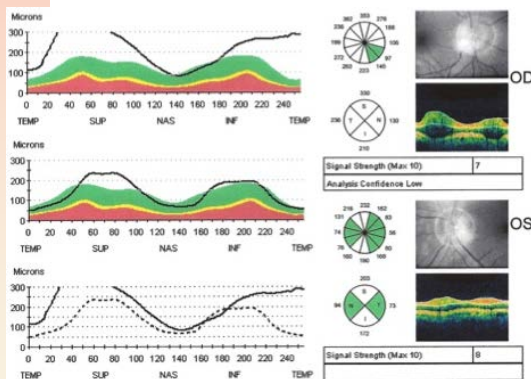

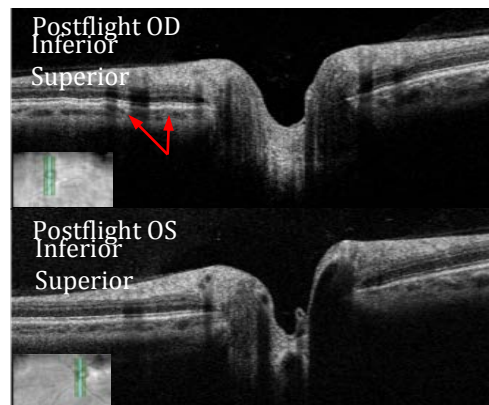

Optical Coherence Tomography (OCT) measures





Key Brain Areas Potentially Affected by Fluid Shift

Interstitial fluid

CSF Production

CSF Resorption
(AG-Venous/Lymphatic)

Venous Congestion



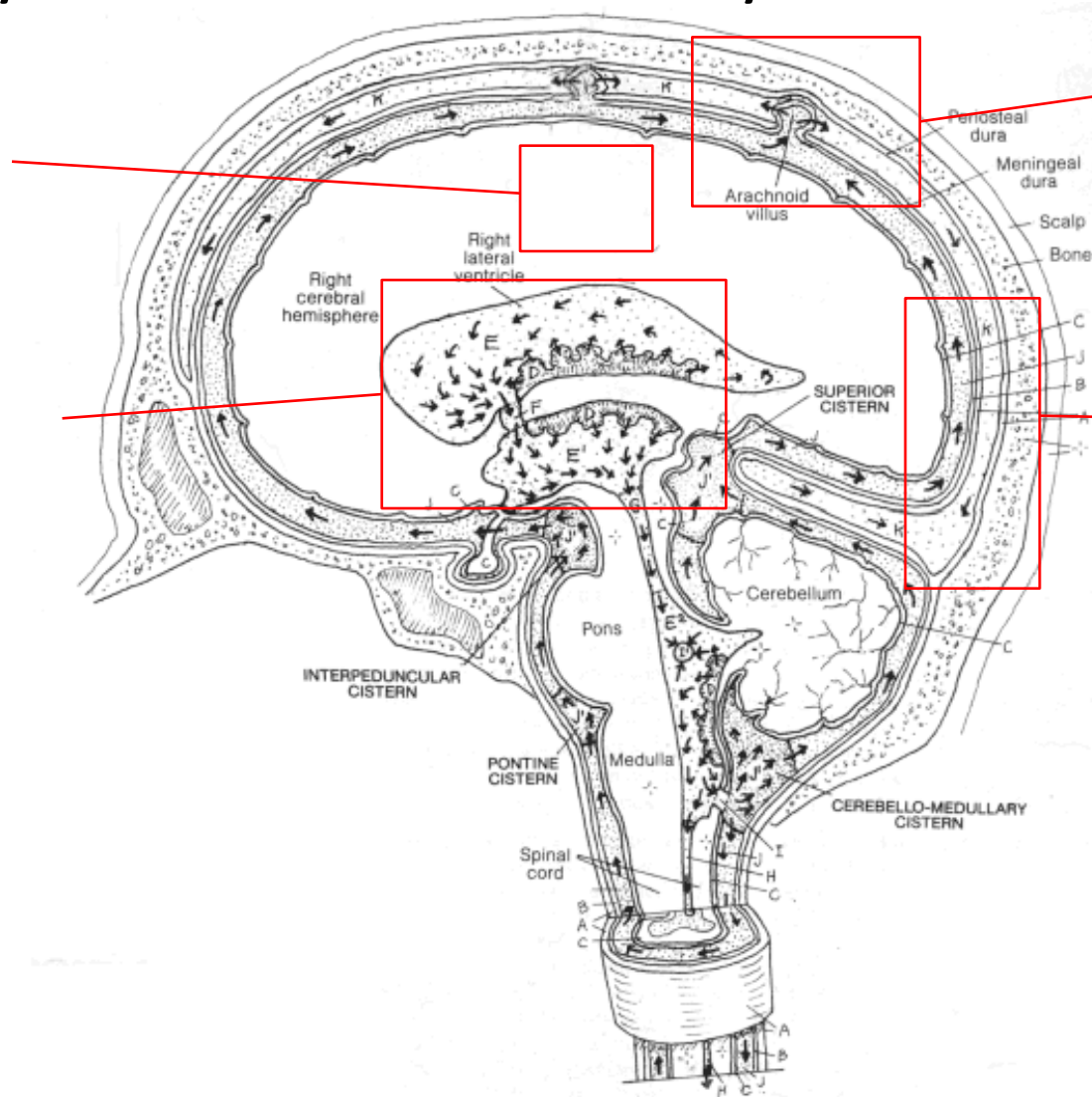

The Brain is an Expansile Vascular Organ Within
a Rigid Cranium: An swollen brain can impair blood flow to itself





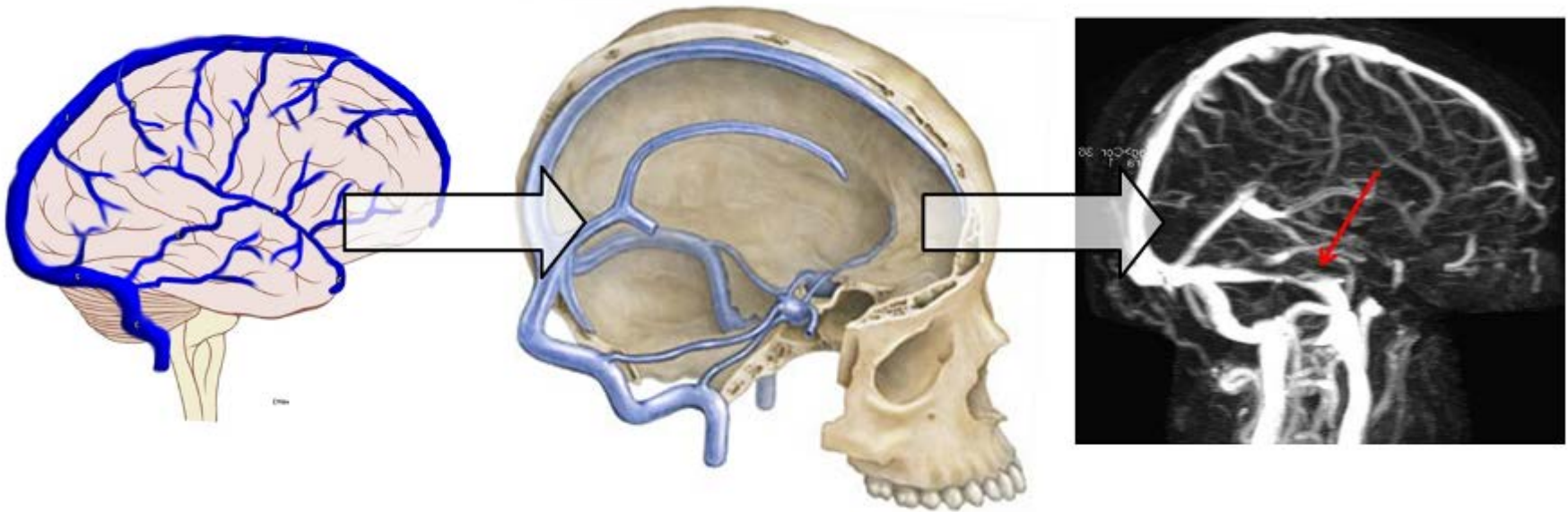



Expanding Brain Parenchyma & Cerebellum Compresses Transverse Sinus





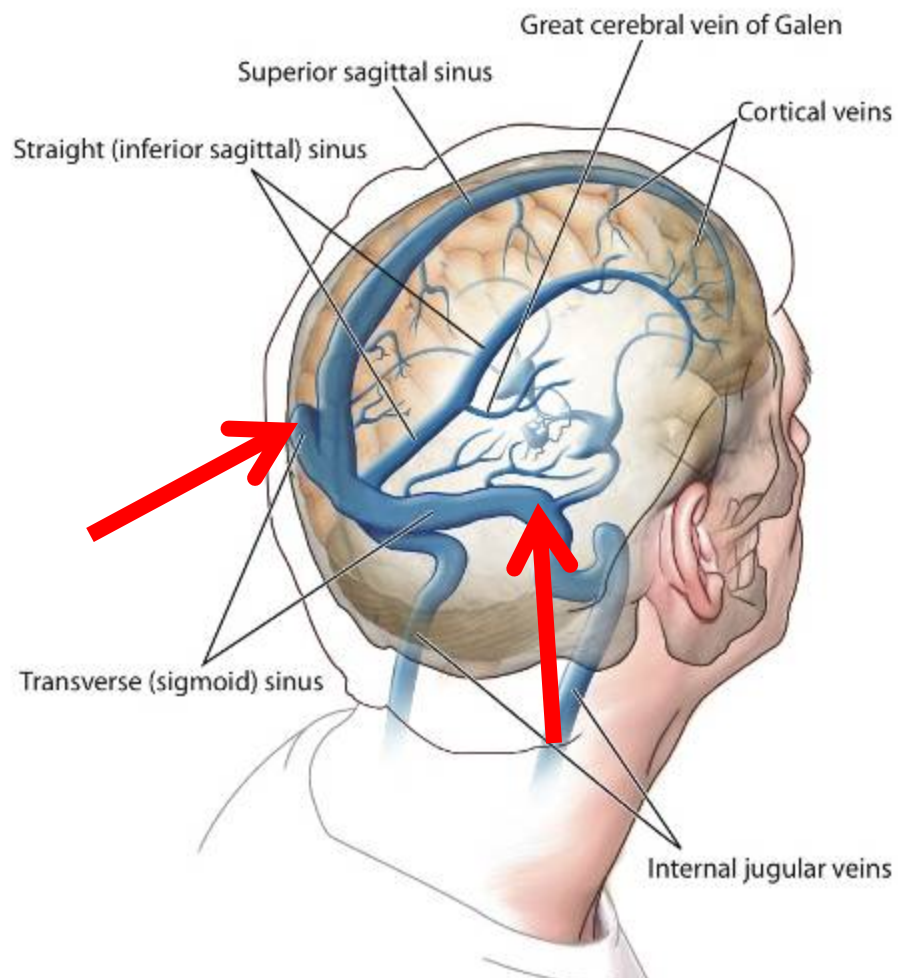

Vision Impairment & Intracranial Pressure Risk Update

Case Definition for Spaceflight-Induced Intracranial Hypertension

Least Severe Symptoms

Class 0

- < .50 diopter cycloplegic refractive change
- No evidence of papilledema, nerve sheath distention, choroidal folds, globe flattening, scotoma or cotton wool spots compared to baseline.

Class 1

- Refractive changes $\geq$.50 diopter cycloplegic refractive change and/or cotton wool spot
- No evidence of papilledema, nerve sheath distention, choroidal folds, globe flattening, scotoma compared to baseline.
- CSF opening pressure (if measured) $\leq$ 25 cmH₂O

Treatment: repeat OCT & visual acuity in 6 weeks

Class 2

- Class 1 plus:
- Choroidal folds and/or optic nerve sheath distention and/or globe flattening and/or scotoma
- No evidence of papilledema
- CSF opening pressure $\leq$ 25 cm H₂O (if measured)

Treatment: Repeat OCT, cycloplegic refraction, fundus exam and threshold visual field every 4 -6 weeks x 6 months, repeat MRI in 6 months

Most Severe Symptoms

Class 3

- Class 2 plus:
- Papilledema of Grade 0-2.

Treatment: repeat OCT, cycloplegic refraction, fundus exam and threshold visual field every 4 -6 weeks x 6 months, repeat MRI in 6 months

Class 4

- Class 3 plus:
- Papilledema Grade 2 or above.
- Presenting symptoms of new headache, pulsatile tinnitus and/or transient visual obscurations
- CSF opening pressure $>$ 25 cm H₂O

Institute treatment protocol as per CPG – LP, repeat MRIs, pharmaceutical intervention

Integrated Pre/In/Post-Flight VIIP Medical and Research Testing



Preflight Exams

In-flight Exams

Post flight Exams



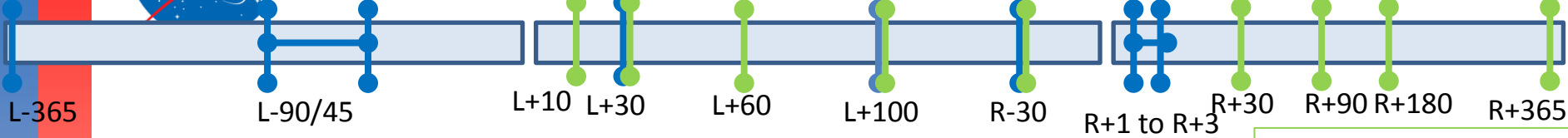

Acceptable up to L-365 days

L-90/45 days

L+30 & R-30,
L+100 if requested
(+/- 7 days) &
as clinically indicated

L+10, 30, 60, 100
& R-30,
(+/- 7 days)

R+1 to R+3
(or as soon as possible) 30, 90,
180, 365

MRI

Of Brain and Orbits
Without Contrast

Ultrasound

Eye/Orbit

Fundoscopy -

PanOptic
Ophthalmoscope

Tonometry

Visual Acuity

Including Amsler Grid
Testing

Other Tests -

biomicroscopy (slit
lamp), high resolution
retinal photography,
OCT (high resolution),
and A-Scan.

Ultrasound

Eye/Orbit

Fundoscopy -

PanOptic
Ophthalmoscope

Tonometry

Visual Acuity

Including Amsler Grid
Testing

Ultrasound

Eye/Orbit

Fundoscopy -

PanOptic
Ophthalmoscope

Tonometry

Visual Acuity

Including Amsler Grid
Testing

Blood
Pressure

Vascular
Compliance

MRI

Of Brain and Orbits
Without Contrast

Ultrasound

Eye/Orbit

Fundoscopy -

PanOptic
Ophthalmoscope

Tonometry

Visual Acuity

Including Amsler Grid
Testing

Other Tests -

biomicroscopy (slit
lamp), high resolution
retinal photography,
OCT (high resolution),
and A-Scan.

Vascular
Compliance

New Research Protocol

Research

Medical Ops



Clinical Implications

- Potential disability secondary to vision loss in astronauts susceptible to optic disc edema or choroidal folds
- Potential for long-term sequelae due to optic nerve cells ischemia (visual field defect or loss)
- Potential effect on white matter (senility, dementia, etc.)
- Decreased functional ability due to IIH
- Unknown contribution to space motion sickness, asthenia, or functional impairments
- Potential to worsen with repetitive flights or long term space missions



Questions?